# Antineutrophil cytoplasmatic antibody positive systemic vasculitis in a patient treated with propylthiouracil

Sara Vieira Silva<sup>1</sup>, João Pedro Ferreira<sup>1</sup>, Sandrine Carvalho<sup>1</sup>, Filipa Seabra<sup>1</sup>, António Marinho<sup>1</sup>

ACTA REUMATOL PORT. 2013:38:302-305

## **ABSTRACT**

The development of antineutrophil cytoplasmatic antibody (ANCA) during therapy with propylthiouracil (PTU) is not uncommon but occasionally has clinical significance. Risk factors associated with the development of ANCA associated systemic vasculitis when taking PTU have been described. We report and discuss a case with PTU-induced ANCA vasculitis with severe systemic manifestations.

Keywords: ANCA; systemic vasculitis; PTU.

## **RESUMO**

O desenvolvimento de anticorpos anti-citoplasma de neutrófilos (ANCA) durante o tratamento com propiltiouracilo (PTU) não é raro, no entanto, apenas em alguns casos tem significado clínico. Alguns fatores de risco de desenvolvimento de vasculite sistémica associada a ANCA com a toma de PTU têm sido descritos. Apresentamos e discutimos um caso de vasculite associada a ANCA induzida pelo PTU com graves repercusões sistémicas.

Palavras-chave: ANCA; Vasculite sistémica; PTU

#### INTRODUCTION

Anti-neutrophil cytoplasmatic antibodies (ANCA) are significant markers for certain small-vessel vasculitis, like Wegener s granulomatosis, Churg-Strauss syndrome, renal limited vasculitis, anti-glomerular basement membrane antibody disease or inflammatory bowel diseases. Two patterns are recognized: a cytoplasmatic

1. Hospital Geral de Santo António - Centro Hospitalar do Porto

(c-ANCA), almost exclusively caused by antibodies against proteinase 3, and a perinuclear pattern (p-ANCA) which can be caused by a variety of antibodies reacting with different neutrophil granule constituents as myeloperoxidase (MPO), human leucocyte elastase and lactoferrin<sup>1</sup>. Etiology of ANCA-associated vasculitis is largely unknown. There is evidence that drugs<sup>2,3</sup> from different classes, such as antibiotics, anti--thyroid, anti-tumor necrosis factor-alfa and psychoactive agents, can cause vasculitis in sporadic cases<sup>4,5</sup>. Propylthiouracil (PTU) is one of the most frequent drug implicated. Despite the high prevalence of PTU-induced ANCA (estimated from 20-64% in cross sectional studies) only a subset of patients develop clinical significant ANCA-associated vasculitis (AAV)6,7,8,9. The mechanisms involved in PTU-induced AAV are far from being fully understood. The spectrum of manifestations is wide and ranges from less specific syndromes to single organ involvement and life-threatening vasculitis6. We report a case of PTU-induced AAV with systemic involvement and life threatening manifestations.

#### **CASE REPORT**

A 65-year-old portuguese woman was admitted for uncontrolled hyperthyroidism in perspective for thyroid surgery. Ten years before she had a diagnosis of hyperthyroidism and since then she was treated with methimazole, which was suspended one year before with evidence of controlled disease. She had a past of smoking with chronic bronchitis, hypercholesterolemia, hypertension, venous insufficiency and a long history of hypersensitivity to many drug classes, described mostly as skins lesions. Eight weeks before the admission she was started on PTU (150mg/day) due to a relapse of hyperthyroidism (TSH<0.008 uIU/mL, NR 0,27-4,2uUI/mL, free T3=17.70 ng/dL, NR 2,0-4-4pg/mL, and free T4=4.93 ng/L, NR 0,93-1,7ng/dL).

Six weeks later she developed fever and dry cough. She was admitted in the emergency department where she presented leucopenia (660/uL, NR 4000-11000/uL) with severe neutropenia (20/uL, NR 2000-7500/uL), without anemia or thrombocytopenia. Chest x-ray was clear, urine sediment and blood gas analyses were normal. Her MASCC risk score for febrile neutropenia was 24. She was diagnosed with agranulocytosis secondary to PTU and upper respiratory tract infection. PTU was suspended, blood cultures were collected and she was sent home in treatment with ciprofloxacin, prednisolone and propranolol.

Reevaluated three days later she had better neutrophils count (340/uL, NR 2000-7500/uL) and thyroid function (TSH=0.01uUI/mL, NR 0,27-4,2uUI/mL, free T3=6.1pg/mL, NR 2,0-4-4pg/mL and free T4=2.0 ng/dL, NR 0,93-1,7ng/dL), but she maintained fever and was proposed for admission as inpatient for clinical surveillance and subsequent thyroid surgery. She started on lugols solution for surgery preparation but at 48-72 hours she developed symptoms of sialoadenitis and a purpuric rash with papules, nontender or pruriginous, mostly in the face, trunk and upper limbs, with palmar and plantar involvement (Figures 1 and 2).

She then evolved with abdominal pain, in a belt pat-

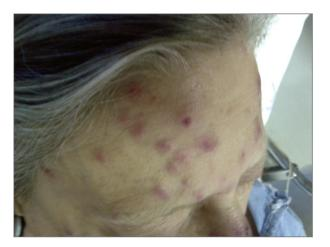

**FIGURE 1.** Purpuric rash with papules, non tender or pruriginous, mostly in the face

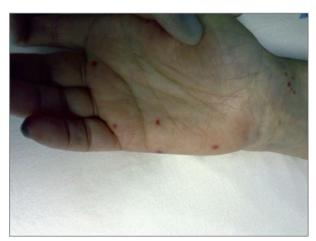

**FIGURE 2.** Purpuric rash with papules, non tender or pruriginous, with palmar and plantar involvement

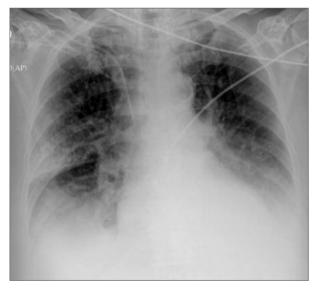

**FIGURE 3.** Chest radiography with bilateral multiple patchy opacities

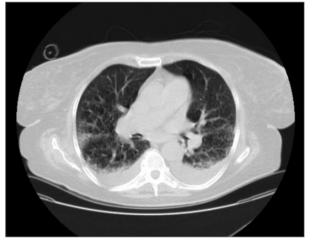

**FIGURE 4.** Toraco-abdomino tomography (without iv contrast) with bilateral multifocal consolidation along the bronchovascular bundle with mild ground-glass opacity and splenic infarctations

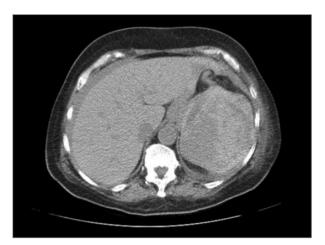

**FIGURE 5.** Toraco-abdomino tomography (without iv contrast) with bilateral multifocal consolidation along the bronchovascular bundle with mild ground-glass opacity and splenic infarctations

tern, accompanied by a rise in pancreatic enzymes, and a rapidly progressive respiratory distress and global respiratory failure associated with hypotension responsive to volume. At this time she was admitted in ICU department, with extensive areas of skin necrosis and respiratory failure (ratio pO2/FiO2<200). Laboratory values showed hypoproliferative anemia, elevation of pancreatic enzymes (amylase=600U/L, NR 0--53U/L, and lipase=624U/L, NR 30-190U/L), mild hematuria (2 to 5 erythrocytes/field of 400x, NR 0-2 erythrocytes/fiel of 400x) and subnephrotic proteinuria (protein/creatinine 1,0g/mmol, NR < 0,45g/mmol) without dysmorphic erythrocytes, elevated erytrocyte sedimentation rate and C-reactive protein. Culture tests were consistently negative. Immunologic studies showed hypergammaglobinemia (IgM), complement consumption (C3=76,0mg/dL, NR 81-167mg/dL, and C4=7,0mg/dL, NR 11-43mg/dL), positive ANA with a speckled pattern (1/320, NR<1/80) and ANCA (1/640, NR <1/20) with a perinuclear pattern with elevated anti-MPO antibodies. Anti-double-stranded DNA, anti--Sm, anti-U1 ribonucleic protein, anti-SSA, anti-SSB and anti-histones) were all negative. Chest radiographs now showed bilateral multiple patchy opacities (Figure 3) and a chest-abdominal CT scan revealed bilateral multifocal consolidation along the bronchovascular bundle with mild ground-glass opacity and splenic infarctations (Figures 4 and 5). Histological examination of skin lesoins biopsy showed leucocytoclastic vasculitis (Figure 6) - Direct and indirect immunofluorescence were not available.

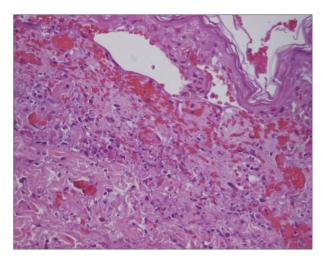

**FIGURE 6.** Skyn biopsy with leukocystoclastic vasculitis (x40)

At this point the diagnosis of systemic p-ANCA vasculitis was made, with polyglandular, lung, splenic and skin involvement, probably secondary to PTU. She went on a short course of high dose metylprednisolone (1g/day), following of 1mg/kg of prednisolone (two weeks with subsequent withdraw) and thyroid surgery, with complete vasculitis remission, with ANA and p-ANCA levels returning negativel six months later.

### DISCUSSION

The mechanisms of PTU-induced AAV are ill-defined and are probably multifactorial. PTU may play an immunogenic effect on T cells, which stimulates B cells producing ANCA, and also by binding to MPO, it may modify the configuration of the neutrophils resulting with triggered autoimmune response<sup>6,10</sup>. This probably explains the p-ANCA pattern with production of anti--MPO classically described in these cases. PTU-induced AAV seem to develop mostly in younger females, probably because of greater prevalence of thyroid disease in young women6. Long-standing therapy using PTU might be a risk factor for developing clinically evident vasculitis and relapse of hyperthyroidism was reported as another risk factor<sup>11-13</sup>, which occurred in our patient. The clinical manifestations of PTU-induced AAV are similar to those of other primary vasculitis. Kidney is the most common involved organ, featuring from mild hematuria and proteinuria to rapidly progressive glomerulonephritis. Cutaneous involvement is also common and may present as different patterns of skin changes<sup>12,14</sup>, while pulmonary manifestations more commonly occur as alveolar hemorrhage with some patients presenting interstitial pneumonia and acute respiratory distress syndrome<sup>6</sup>. In the presented case, our patient evolved mostly with skin involvement. confirmed by histology, and interstitial lung disease, from which we unfortunately did not get a bronchoalveolar lavage. In 1994 Chapell Hill Conference defined the criteria for AAV, which was updated by Gae et al<sup>6</sup> at 2009 with three more criteria added: clinical findings related to the suspected drug and resolving with its discontinuation, serum ANCA positivity and exclusion of other conditions mimicking vasculitis. Systemic lupus erythematosus (SLE) was also considered, namely drug-induced SLE. This diagnosis was disregarded attending to the absence of musculoskeletal complains, serositis and other characteristic clinical findings in our patient and the absence of SLE antibodies other than low titer ANA. By opposite, the patient age, proeminent lung and skin involvement and serum p-ANCA high titer made AAV the most probable diagnosis<sup>15,16</sup>. Regarding treatment, primary vasculitis pathogenesis is different from PTU-induced AAV, and treatment should be based on individual assessment. In PTU-induced AAV an immediate cessation of the drug after diagnosis will probably be enough for those with clinically limited disease. For patients with severe and active organ involvement intensive steroid therapy (with or without immunosuppressive agents) can improve organ function and prevent progression to severe, irreversible disease<sup>6,11</sup>. Maintenance therapy may not be necessary<sup>11</sup>. The overall outcome of PTU-induced AAV is much better than primary vasculitis probably because of cessation of the potential immunogenic stimulus.

#### CONCLUSION

Since many patients treated with PTU have ANCA positivity but only few develop systemic vasculitis syndromes, early recognition of signs and symptoms related to vasculitis is the best way to prevent the worst consequences<sup>6</sup>. ANCA screening without clinical manifestations showed no benefit<sup>10</sup>.

## CORRESPONDENCE TO

Sara Vieira Silva Rua D. Manuel II n°278 1° esquerdo 4050-343 Porto, Portugal E-mail: nevessp@gmail.com

#### REFERENCES

- Cin M, Gursoy A, Morris Y, Aydintug T, Kamel N, Gullu S. Prevalence and clinical significance of antineutrophil cytoplasmatic antibody in Graves' patients treated with propylthiouracil. Int. J. Clin. Pract 2009: 63:299-302
- M. Radi c, D. Martinovi c Kaliterna, J. Radi c Drug-induced vasculitis: a clinical and pathological review. Neth J Med 2012; 70:12-17
- 3. SM ten Holder, MS Joy, RJ Falk Cutaneous and systemic manifestations of drug induced vasculitis. Ann Pharmacother 2002;36:130-147.
- Choi HK, Merkel PA, Walker AM, Niles JL. Drug-associated antineutrophil cytoplasmic antibody-positive vasculitis: prevalence among patients with high titers of antimyeloperoxidase. Arthritis Rheuma 2000; 43: 405-413
- Dolman KM, Gans RO, Vervaat TJ, Zevenbergen G, Maingay D, Nikkels RE, Donker AJ, von dem Borne AE, Goldschmeding R. Vasculitis and antineutrophil cytoplasmic autoantibodies associated with propylthiouracil therapy. Lancet 1993;342:651-652.
- Gao Y, Zhao MH. Review article: drug-induced antineutrophil cytoplasmatic antibodyassociated vasculitis. Nephrology 2009:14:33-41.
- Gao Y, Zhao MH, Guo XH, Wang HY. The prevalence and target antigens of antithyroid drugs induced antineutrophil cytoplasmatic antibodies (ANCA) in Chinese patients with hyperthyroidism. Endoc. Res 2004;30: 205-213
- 8. Slot MC, Links TP, stegeman CA, Tervaert JW. Occurence of antineutrophil cytoplasmatic antibodies and associated vasculitis in patients with hyperthyroidism treated with anti-thyroid drugs: a long term follow up study. Arthritis Rheum. 2005;53:108-113
- Gunton JE, Stiel J, Clifton-Bligh P, Wilmshurst E, McElduff A. Prevalence of positive anti-neutrophil cytoplasmic antibody (ANCA) in patients receiving anti-thyroid medication. Eur J Endocrinol 2000;142:587.
- 10. Bilge N, Kasifoglu T, Korkmaz C. PTU-induced ANCA-positive vasculitis: an innocent or a life-threatening adverse effect? Rheumatol. Int 2011:11;2280-2285
- Gao Y, Chen M, Ye H, et al. Long-term outcomes of patients with propylthiouracil-induced anti-neutrophil cytoplasmatic auto-antibody-associated vasculitis. Rheumatology 2008;47: 1515-1520
- Bonaci-Nikolic B, Nikolic MM, Andrejevic S, Zoric S, Bukilica M. Antineutrophil cytoplasmatic antibody (ANCA)-associated autoimmune diseases induced by antithyroid drugs: comparison with idiopathic ANCA vasculitis. Arthritis Res Ther 2005;7:1072-1081
- 13. Morita S, Ueda Y, Eguchi K. Anti-thyroid drug-induced ANCA-associated vasculitis: a case report and review of the literature. Endocr J 2000;47:467-470.
- Quax R, Swaak AJG, Baggen MGA. Churg-Strauss Syndrome following PTU treatment. Int. J. Rheumatol 2009; 504105. Epub 2009 Mar 8
- 15. Wu R, Li R. Propylthiouracil-induced autoimmune syndromes: 11 case report. Rheumatol Int 2012;32:679-681
- Aloush V, Litinsky I, Caspi D, Elkayam O. Propylthiouracil-induce autoimmune syndromes: two distinct clinical presentations with different course and management. Semin Arthritis Rheum 2006 Aug; 36:4-9