## Mantle cell lymphoma and systemic sclerosis

Marto G1, Aguiar R2, Barcelos A2

ACTA REUMATOL PORT. 2014;39:82-86

#### **ABSTRACT**

Systemic sclerosis (SSc) is a rare disease with an increased incidence of cancer, but the ocorrence of Non--Hodgkin lymphoma (NHL) is a very uncommon event. We report a case of a 76-year-old female addmited to the hematology clinic with long-term adenopathies and ocasional gastro-intestinal symptomatology. Progressive symmetrical swelling of hands was also noticed. Colonoscopy revealed multiple polyps and histopathology was consistent with Mantle-Cell Lymphoma (MCL)-NHL. R-CHOP (rituximab, cyclophosphamide, doxorubicine, vincristine and prednisone) regimen was promptly iniated with complete response. Persistent swelling of both hands was observed, with thickening of the skin of both hands with proximal extension until the forearm. Biopsy confirmed the diagnosis of scleroderma. Symptomatic and rehabilitation treatment was initiated with mild improvement of symptoms. To our knowledge this is the first case of MCL associated with SSc.

**Keywords:** Mantle cell lymphoma; Systemic sclerosis; Non-Hodgkin lymphoma.

#### INTRODUCTION

Autoimmune-inflamatory systemic diseases, including rheumatoid arthirits, systemic lupus erythematosus, Sjogren's syndrome, dermatomyositis and SSc have an increased incidence of solid tumors, but also lymphoproliferative disorders<sup>1</sup>. SSc is a chronic multisystemic autoimmune disorder characterized by fibrosis and vascular abnormalities on both skin and internal organs. The increased risk of malignancy in patients with SSc has already been described<sup>2</sup>, but the cause is not fully understood. Immunossupressive agents<sup>3-5</sup>, paraneoplastic phenomena<sup>6,7</sup> and chronic B-cell stimulation<sup>8</sup> were linked to the biopathogenesis of cancer in SSc.

The most common malignancies noted are lung, breast and gastrointestinal cancers°. The occurrence of lymphoma is a rare event, with less than 50 cases reported, although a study found an increased incidence of this lymphomas associated with the disease¹⁰. Many subtypes of NHL were described but to our knowledge there has been no report of MCL.

#### **CASE REPORT**

A 76-year-old female was admitted to the hematology clinic due to recent unintended weight loss of 6 kilograms and occasional night sudoresis. She had a 4-year history of multiple adenopathies, which had recently become painful and with progressive enlargement, and occasional gastro-intestinal symptoms namely abdominal pain, diarrhea and rectorrhagia in the past 6 years. She also reported a progressive, symmetrical and mild swelling of hands and feet in the past year. Her medical history was positive for hypertension, dyslipidemia and gastritis. At examination, she presented multiple adenopathies – submandibular, cervical, supraclavicular, axillary, epitrochlear and inguinal, the greater on the left axilla, with 10 cm. No palpable masses or any organomegally were noticed on abdominal evaluation and rectal examination showed no masses or blood. The laboratory tests revealed a normal hemogram; erythrocyte sedimentation rate of 64 mm at first hour; normal liver and renal function; lactic dehydrogenase 208 U/L (normal < 190 U/L); C-reactive protein 5.61 mg/dL; protein electrophoresis with elevation of alpha 2 and gamma globulins; β2 microglobulin 6740 ng/mL (normal range 1100-2300 ng/mL). Colonoscopy demonstrated multiple polyps, particularly distal to the splenic angle of the colon; ileocecal valve was engorged, with a pseudopolypoid aspect, seeming affected by an expansive process. Histopathological examination showed a lymphoproliferative disease with small/medium-sized lymphoid cells, with irregular and hyperchromatic nucleus, without nucleolous and scarce cytoplasm. Immunohistochemical study of the polyps and ilecocecal valve revealed positivity to CD20,

<sup>1.</sup> Serviço de Medicina Interna, Centro Hospitalar Baixo Vouga, EPE. Aveiro

<sup>2.</sup> Serviço de Reumatologia, Centro Hospitalar Baixo Vouga, EPE, Aveiro

blc2, CD43, CD79a and D1 cyclin, consistent with the diagnosis of a MCL-NHL of the colon (Figures 1 and 2). Upper gastrointestinal endoscopy showed erosive bulbitis. Toracoabdominopelvic computed tomography (CT) demonstrated multiple adenopathies: paratracheal, bilateral axilar, celiac trunk, para-aortic and intercavoaortic. The biopsy of an axillary lymph node was consistent with the same diagnosis, with a Ki67 of 50%. The flux cytometry of bone marrow showed no monoclonality of B-lymphocytes, with a normal immunologic phenotype. The diagnosis of a IIIB-staged Mipi 7.5 (high-risk) MCL-NHL was therefore established and the patient started a R-CHOP regimen (rituximab, cyclophosphamide, doxorubicine, vincristine and prednisone). After 6 cycles, she achieved a completed response. NHL-related symptoms dramatically improved, but bilateral hand swelling was still present. The patient was referred to the dermatology clinic. Physical examination revealed thickening of the skin in both hands with proximal extension up to the forearm, without skin ulcers. Histopathological analysis of a biopsy of the skin confirmed the diagnosis of scleroderma. The autoimmunity study showed a strongly positive test for antinuclear antibodies (ANA) (>1/1260 IU with a centromeric pattern) and anti-centromere antibodies (>1/640 IU) with negative anti-scl 70 antibodies. The patient was started on pentoxifylline and referred to the rheumatology clinic. In a more exhaustive inquiring, the patient confirmed she had Raynaud phenomena triggered by cold exposition on her hands and feet with 2 years duration. The sclerodactily was quite painful and caused functional limitation. Moreover, she also had recent onset of non-selective dysphagia. She denied dyspnoea, cough, digital ulcers or any other symptoms. Physical examination revealed tight, shiny and atrophic skin over the face and fingers and face telangiectasias. There was no calcinosis. Nifedipine was added and physiotherapy was started. The patient didn't tolerate nifedipine due to dizziness and headache, but the hand pain relieved with physiotherapy. Chest high resolution CT didn't revealed pulmonary fibrosis. Lung function tests (DLCO, spirometry, vital capacity) were inconclusive due to lack of collaboration. Transthoracic echocardiography revealed mild left ventricular hypertrophy, preserved systolic function, impared relaxing diastolic pattern and an estimated pulmonary systolic arterial pressure of 41 mmHg. The patient refused any further investigation. After three years of follow-up, the patient is stable, with sustained remission of the lymphoma and no new symptoms related to systemic scle-

#### DISCUSSION

MCL was known like as an indolent variant of mature B-cell NHL<sup>11</sup>, but it often behaves as an aggresive form, requiring treatment at presentation. MCL was previously referred to as mantle zone lymphoma, centrocytic lymphoma, intermediate lymphocytic lymphoma or lymphocytic lymphoma of intermediate differentiation<sup>12</sup>. Incidence increases with age, with a median age of 68 years at diagnosis. Approximately 75 percent of affected individuals are male and IT is more common in caucasians than in afro-americans<sup>13</sup>. The

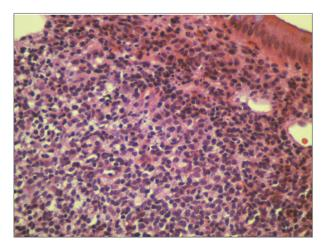

**FIGURE 1.** H & E (400x): Biopsy of colon showing diffuse proliferation of small/medium-sized lymphoid cells

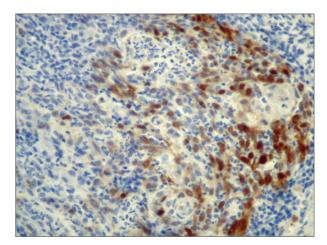

FIGURE 2. H & CyclinD1 (400x): Biopsy of colon showing intense reactivity for CyclinD1

majority of patients present with advanced stage disease. The primary presentation is often lymphadenopathy (75%), with the remaining presenting initially with extranodal disease<sup>14</sup>. MCL can involve any region of the gastrointestinal tract, with a colic involvement of 90 percent of cases, usually with polyps found in colon and small bowel<sup>15</sup>, as we found in our case. Histolologicaly, the pattern may be diffuse, nodular, mantle zone, or a combination of the three and tumor cells are usually small to medium-sized B lymphocytes with irregular nuclei, tipically CD5+ and CD23-, with nuclear staining cyclin D1 present in more than 90 percent of cases. The majority of MCL cases are believed to derive from naïve pre-germinal centre B cells of the mantle zone, and a minority from marginal zone or peripheral blood memory B cells. All patients with MCL demonstrate increased cell division and replication. Overexpression of the cyclin D1 gene is present in most cases<sup>16</sup>, while a minority is thought to overexpress other cell cycle mediatores, like cyclin D2 and D3. Most patients will require treatment of MCL at the moment of diagnosis, but there is a small subset of patients with a more indolent course who won't. Chemoimmunotherapy remains the main treatment modality. R-CHOP and R-CVP (cyclophosphamide, vincristine, prednisone plus rituximab) are the preferred treatments. Intensive chemoimmunotherapy R-Hyper-CVAD (rituximab plus hyperfractionated cyclophosphamide, vincristine, doxorubicin and dexamethasone) and off-label BR (bendamustine and rituximab) are alternative treatments, occasionally employed. The course and prognosis of MCL are variable, with median overall survival between three to four years. MIPI (Mantle Cell Lymphoma International Prognostic Index), IPI (International Prognostic Index) and FLIPI (Follicular Lymphoma International Prognostic Index) are examples of prognosis indexes that were developed in the last years, with evidence showing that FLIPI gathers better prognostic information<sup>17</sup>. Recently, Ki-67 staining, a cellular marker of proliferation was associated with a worse prognosis<sup>18</sup>.

The prevalence of malignant neoplasia in SSc is estimated between 3.6% to 10.7% and identified risk factors for malignancy are old age, female gender and diffuse skin involvement<sup>2</sup>. Malignancy in SSc may coincide with the diagnosis or may be a consequence of treatment for it or another condition.

Lung and breast cancer remain the most frequently reported types of malignancy, followed by gastrointestinal cancers<sup>2</sup>. There is a close relationship between scleroderma-related abnormalities of esophageal motility, the development of Barret metaplasia and the sub-

sequent development of adenocarcinoma of the esophagus<sup>19,20</sup>. There is no clear explanations at the moment for the frequency of lymphomas and hematological malignancies in patients with SSc. It has been suggested that it may be incidental or secondary to an emergence of a malignant clone from a pool of polyclonal chronically stimulated B-cells<sup>21</sup>, deficiency of T and NK cells<sup>21-23</sup>, or common genetic background that predisposes to both disorders, like the HLA-DR5 haplotype<sup>24</sup>.

Recently, a systematic review of all cases of NHL reported in association with SSc was published by Vettori et al<sup>25</sup>. The T-cells NHL were angioimmunoblastic and diffuse large cell subtypes. Subtypes of NHL were all of the B-cell type and included chronic lymphocytic leukemia<sup>10</sup>, mucosa-associated lymphoid tissue-type (MALT)<sup>26,27</sup>, *Helicobacter pylori* associated MALT<sup>28</sup>, small lymphocytic follicular<sup>10</sup>, diffuse large cell<sup>29,8</sup>, Pinkus variant of skin and muscle<sup>30</sup> and intermediate lymphocytic<sup>31</sup>. More recently, was described a case report of a small lymphocytic lymphoma in a patient with CREST syndrome was described<sup>32</sup>.

Raynaud's phenomenon and scleroderma-like syndrome may occasionally be a paraneoplastic rheumatic disease<sup>33</sup>. While several studies<sup>34</sup> have demonstrated an increased frequency of lung, esophageal and breast cancer in patients with scleroderma, there are only a few observations of scleroderma-like syndrome preceding the manifestation of cancer. Very little is known about potential mechanisms underlying this connection<sup>35</sup>.

Several mechanisms could explain the relationship between malignancy and scleroderma. For example: multiple chemotherapeutic agents have been implicated as potential causes of scleroderma-like disease or severe Rayhnaud's phenomena<sup>36</sup>, radiation therapy may cause localized scleroderma in patients without a prior history of connective tissue disease<sup>37</sup>.

In the other hand, lymphoproliferative diseases are one of the most common group of disorders associated with autoimmune disturbances<sup>38</sup>. The presence of ANA in patients with NHL isn't an uncommon phenomena since in the past, a significant incidence of ANA was demonstrated before any treatment in NHL patients. Specifically, ANA directed against mitotic-associated or mitotic apparatus proteins have been found in the sera of patients with MCL<sup>39</sup>. Neverthless, its significance or prognostic importance isn't established.

In this particular case, the patient had a close temporal relationship between cancer diagnosis and systemic sclerosis clinical onset, which raises the possibility that the presence of one disease may be implicated in the subsequent development of the second or may influence the behaviour of the second patology.

To our knowledge, this is the first case report of MCL associated with SSc. Older age and female gender were known risk factors present in our case. Our patient didn't seek medical care until severe symptomatology related to lymphoma developed. We postulate that a humoral or cell mediated immune process initiated by the lymphoma was responsible for the development of SSc in our patient.

In conclusion, patients with SSc probably need close vigilance for symptoms suggestive of malignancy. At the same time, the clinicians should further investigate concomitant symptoms not related with LNH (such as Raynaud phenomena) and/or their treatment, particularly if persistent after complete remission of the disease.

#### **CORRESPONDENCE TO**

Gonçalo Marto Rua dos Arcos, nº 10 2660-130 Santo Antão do Tojal Portugal E-mail: marto.goncalo@gmail.com

#### REFERENCES

- Szekanecz É, Szamosi S, Horváth Á, et al. Malignancies associated with systemic sclerosis. Autoimmu Rev 2012; 11(12): 852-855.
- 2. Wooten M. Systemic sclerosis and malignancy: A review of the literature. South Med J 2008; 101(1):59-62.
- 3. Askling J et al. Anti-tumour necrosis factor therapy in rheumatoid arthritis and risk of malignant lymphomas: Relative risks and time trends in the Swedish Biologics Register. Ann Rheum Dis 2009; 68(5): 648-653.
- Asten P, Barrett J, Symmons D. Risk of developing certain malignancies is related to duration of immunosuppressive drug exposure in patients with rheumatic diseases. J Rheumatol 1999; 26 (8): 1705-1714.
- 5. Bernatsky S, Clarke AE, Suissa S. Hematologic malignant neoplasms after drug exposure in rheumatoid arthritis. Arch Intern Med 2008; 168(4): 378-381.
- Shah AA, Rosen A. Cancer and systemic sclerosis: Novel insights into pathogenesis and clinical implications. Curr Opin Rheumatol 2011; 23 (6):530-535.
- 7. Racanelli V, Prete M, Minoia C, Favoino E, Perosa F. Rheumatic disorders as paraneoplastic syndromes. Autoimmunity Reviews 2008; 7 (5): 352-358.
- 8. Kojima M et al. Malignant lymphoma in patients with systemic rheumatic disease (rheumatoid arthritis, systemic lupus erythematosus, systemic sclerosis, and dermatomyositis): A clinicopathologic study of 24 Japanese cases. Int J Surg Pathol; 2006; 14 (1):43-48.
- 9. Derk CT, Rasheed M, Artlett CM, Jimenez SA. A cohort study of cancer incidence in systemic sclerosis. J Rheumatol 2006; 33 (6):1113-1116.
- Szekanecz E, Szamosi S, Gergely L, Keszthelyi P, Szekanecz Z, Szucs G. Incidence of lymphoma in systemic sclerosis: a re-

- trospective analysis of 218 Hungarian patients with systemic sclerosis. Clin Rheumatol 2008; 27 (9):1163-1166.
- 11. Harris NL et al. A revised European-American classification of lymphoid neoplasms: A proposal from the International Lymphoma Study Group. Blood 1994; 84 (5):1361-1392.
- 12. Weisenburger DD, Kim H, Rappaport H. Mantle-zone lymphoma: A follicular variant of intermediate lymphocytic lymphoma. Cancer 1982; 49 (7):1429-1438.
- 13. Zhou Y et al. Incidence trends of mantle cell lymphoma in the United States between 1992 and 2004. Cancer 2008; 113 (4):791-798.
- Argatoff LH, Connors JM, Klasa RJ, Horsman DE, Gascoyne RD. Mantle cell lymphoma: A clinicopathologic study of 80 cases. Blood 1997; 89 (6):2067-2078.
- 15. Ruskone-Fourmestraux A et al. Multiple lymphomatous polyposis of the gastrointestinal tract: Prospective clinicopathologic study of 31 cases. *Gastroenterology* 1997; 112 (1):7-16.
- 16. Rimokh R, Berger F, Delsol G, et al. Detection of the chromosomal translocation t(11;14) by polymerase chain reaction in mantle cell lymphomas. Blood 1994; 83 (7):1871-1875.
- 17. Salaverria I, Zettl A, Beà S, et al. Specific secondary genetic alterations in mantle cell lymphoma provide prognostic information independent of the gene expression-based proliferation signature. J Clin Oncol 2007; 25 (10):1216-1222.
- 18. Andersen NS, Jensen MK, De Nully Brown P, Geisler CH A. Danish population-based analysis of 105 mantle cell lymphoma patients: Incidences, clinical features, response, survival and prognostic factors. Eur J Cancer 2002; 38 (3):401-408.
- 19. Halpert RD, Laufer I, Thompson JJ, Feczko PJ. Adenocarcinoma of the esophagus in patients with scleroderma. Am J Roentgenol 1983; 140 (5):927-930
- Katzka DA, Reynolds JC, Saul SH, et al. Barrett's metaplasia and adenocarcinoma of the esophagus in scleroderma. Am J Med 1987; 82 (1):46-52.
- 21. Frizzera G. Immunosuppression, autoimmunity, and lymphoproliferative disorders. Hum Pathol 1994; 25 (7):627-629.
- Sato S, Fujimoto M, Hasegawa M, Takehara K. Altered blood B lymphocyte Homeostasis in systemic sclerosis - Expanded naive B cells and diminished but activated memory B cells. Arthritis Rheum 2004; 50 (6):1918-1927. doi:10.1002/art.20274
- Horikawa M, Hasegawa M, Komura K, Hayakawa I, Yanaba K, Matsushita T, Takehara K, Sato S. Abnormal natural killer cell function in systemic sclerosis: Altered cytokine production and defective killing activity. J Invest Dermatol 2005; 125 (4):731--737.
- Lee P, Alderdice C, Wilkinson S, Keystone EC, Urowitz MB, Gladman DD. Malignancy in progressive systemic sclerosis-association with breast carcinoma. J Rheumatol 1983; 10 (4): 665--666.
- 25. Vettori S, Staibano S, Mascolo M, Ilardi G, Valentini G. Non-Hodgkin's lymphoma in systemic sclerosis: case and literature review. Clin Rheumatol 2010; 29 (1):1-6.
- Prochorec-Sobieszek M, Mielnik P, Wagner T, Chwalinska-Sadowska H. Mucosa-associated lymphoid tissue lymphoma (MALT) of salivary glands and scleroderma: a case report. Clin Rheumatol 2004; 23 (4):348-350.
- 27. Miller M, Loffe V, Ruffin WK, Giri PGS. Primary MALT lymphoma of the dura in a patient with active scleroderma. Clin Adv Hematol Oncol 2004; 2 (12):815-819.
- 28. Arnaud L, Chryssostalis A, Terris B, Pavy S, Chaussade S, Kahan A, Allanore Y. Systemic sclerosis and gastric MALT lym-

- phoma. Joint Bone Spine 2006; 73 (1):105-108.
- 29. Suzuki A, Ohoike H, Kitagawa Y, Matsuoka Y, Irimajiri S. Progressive Systemic-Sclerosis Complicated with Primary Cerebral Malgnant-Lymphoma. Intern Med 1994; 33 (9):557-559.
- 30. Parma M, Sita G, Guffanti A, Bianchi F, Colombi M, Baldini L. Multilobated B cell lymphoma (Pinkus variant) with isolated muscular localization in a patient with systemic sclerosis: A case report. Ann Hematol 1996; 73 (1):43-45.
- 31. Baldini L, Guffanti A, Ferrari A, Castagnone D, Mascagni B, Fracchiolla N, Colombi M, Maiolo AT. Uncommon Clinical Presentation of a Lymphocytic Lymphoma of Intermediate Differentiation in a Patient with Systemic Sclerosis. Br J Haematol 1994; 86 (3):657-658.
- 32. William BM, Harbert T, Ganti AK, Bierman PJ (2011) Small lymphocytic lymphoma in a patient with CREST syndrome. Hematol Oncol Stem Cell Ther 2011; 4 (3):132-135.
- 33. Chakravarty E, Genovese MC. Rheumatic syndromes associated with malignancy. Curr Opin Rheumatol 2003; 15:35–43.

- 34. Abu-Shakra M, Guillemin F, Lee P. Cancer in systemic sclerosis. Arthritis Rheum 1993; 36: 460–4.
- Ami A. Shah, Antony Rosen, Laura Hummers, Fredrick Wigley, and Livia Casciola-Rosen. Close Temporal Relationship Between Onset of Cancer and Scleroderma in Patients With RNA Polymerase I/III Antibodies. Arthritis Rheum 2010; 62, (9): 2787–2795.
- Clowse ME, Wigley FM. Digital necrosis related to carboplatin and gemcitabine therapy in systemic sclerosis. J Rheumatol 2003; 30:1341–1343.
- 37. Colver GB, Rodger A, Mortimer PS, Savin JA, Neill SM, Hunter JA. Post-irradiation morphoea. Br J Dermatol 1989;120:831–5.
- 38. Kaden BR et al, Immune thrombocytopenia in lymhoproliferative disease. Blood, 1979; 53: 545-551.
- 39. Guyomard S et al, Prevalence and pattern of antinuclear autoantibodies in 347 patients with non-Hodkin's lymphoma. Br J Haematol 2003; 123, 90-99.

# JUAN GOMEZ REINO

Lisboa, Portugal 4 de Novembro de 2014

### ewIMID

Madeira, Portugal 5 a 7 de Novembro de 2014