## Spondylodiscitis (Andersson lesion) in psoriatic spondyloarthritis: a rare event successfully treated with anti-TNF therapy

Bruzzese V<sup>1</sup>, Scolieri P<sup>1</sup>, Hassan C<sup>1</sup>, Lorenzetti R<sup>1</sup>, Zullo A<sup>1</sup>

ACTA REUMATOL PORT. 2016;41:169-170

To the Editor,

A 58 year-old woman, suffering from diffuse psoriasis since the age of 22 years, was referred to our Unit due to rheumatic symptoms. Eight year before, she complained of an episode of dactylitis at the right hand, successfully treated with non-steroidal anti-inflammatory drugs (NSAIDs). Two years later arthritis involving hand-fingers (II, III, IV and V proximal and distal interphalangeal bilateral joints) and wrists, feet (II and III proximal and distal interphalangeal bilateral joints), ankles and knees, with severe functional impairment occurred. In addition, a severe pain at the bilateral sacroiliac and coxo-femoral regions developed. The magnetic resonance imaging (MRI) of the pelvis showed bone oedema at the left femoral head and in the subchondral bone of the right acetabulum with coxofemoral effusion and chondropathy. The diagnosis of psoriatic arthritis (PsA) was formulated. She was then treated for 1 year with NSAIDs monotherapy achieving only a temporary relief, and thereafter with methotrexate (15 mg/week) and methylprednisolone (16 mg/ /day). However, due to an inadequate control of disease (Bath Ankylosing Spondylitis Disease Activity Index, BASDAI: 7.1; Visual Analog Scale VAS: 7/10; Disease Activity Score 28, DAS28: 5.3), 2 years later anti-TNF monotherapy (adalimumab 40 mg/every 2 weeks) was started, achieving an improvement for 1 year (DAS: 2.8). Unfortunately, a worsening and spreading of psoriasis occurred, requiring adalimumab interruption. Therefore, methylprednisolone (16 mg/day) therapy was then reintroduced for 1 year. Despite psoriasis improvement (Psoriasis Area Severity Index (PASI) reduction from 30 to 10) a rapidly progressive worsening of peripheral and axial arthritis occurred, with nagging

patients, since only few cases of Andersson lesions were

reported<sup>3</sup>. Third, efficacy of biologics on these lesions in PsA patients was scantly tested. We previously des-

cribed a case of Andersson lesions successfully treated

with anti-TNF therapy, and two further cases were reported<sup>4-6</sup>. Therefore, the present report would indicate

that Infliximab therapy could be effective in treating

and piercing pain at the dorsal rachis causing functional

impairment. A spine MRI scan showed spondylodisci-

tis at D11-D12 (i.e. Andersson lesion), with partial fu-

sion of the vertebral bodies and intraspongiosal oede-

ma (Figure 1A). She was not able to walk or perform

her usual daily activities. When the patient was referred

to our clinic, the BASDAI scored 9.0, the VAS was of

8/10 and the DAS 28 was of 5.6. The HLA B 27 was

negative. The patient underwent another MRI scan of the spine, which showed further worsening of spondylodiscitis with fusion of the vertebral bodies and parenchymal tissue invasion of the vertebral channel (Figure 1B). We started a biologic therapy with infliximab (5 mg/Kg) according to the conventional induction scheme, plus methotrexate (15 mg/week). A marked improvement occurred within 3 months, with no evidence of psoriasis patches (PASI: 0), and improvement of axial and peripheral symptoms (BASDAI: 4.1, VAS: 4, and DAS 28: 3.1). At 10 months, a new spine MRI scan showed absence of both intraspongiosal oedema at D11-D12 vertebral bodies and intracanalicular tissue, with an almost total fusion of the vertebral bodies (Figure 1C). Our case shows some peculiar aspects. Firstly, a dramatic worsening of psoriasis during adalimumab monotherapy was observed, requiring treatment interruption. This is an infrequent paradoxical side effect of biologic therapy reported in the literature<sup>1</sup>. Secondly, Andersson lesions usually occur in ankylosing spondylitispatients<sup>2</sup>. This is a very exceptional event in PsA

<sup>1.</sup> Department of Internal Medicine and Rheumatology, "Nuovo Regina Margherita" Hospital, Rome, Italy;

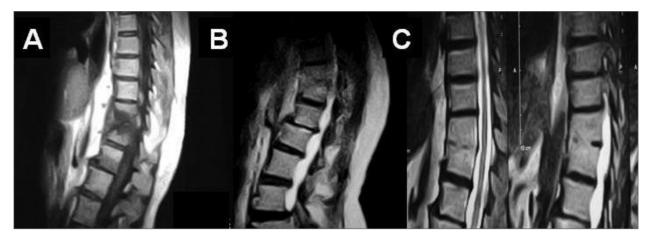

FIGURE 1. (A) Andersson lesion; (B) Parenchymal tissue in the canal; (C) Complete intravertebral fusion

Andersson lesions in PsA patients. Finally, the addition of methotrexate to anti-TNF therapy might have prevented the worsening of psoriasis, as initially occurred during adalimumab monotherapy in our patient, suggesting that the class effect may be eliminated<sup>1</sup>.

In conclusion, Andersson lesions may occur in PsA patients, which may be successfully managed with anti-TNF therapy.

## **CORRESPONDENCE TO**

Vincenzo Bruzzese Medicina Interna e Reumatologia Ospedale Nuovo Regina Margherita, Via Emilio Morosini, 30 00153 Roma, Italia E-mail: vinbruzzese@tiscali.it

## **REFERENCES**

- 1. Wendling D, Prati C. Paradoxical effects of anti-TNF- $\alpha$  agents in inflammatory diseases. Expert Rev Clin Immunol 2014; 10:159–169.
- Kabasakal Y, Garrett SL, Calin A. The epidemiology of spondylodiscitis in ankylosing spondylitis - A controlled study. Br J Rheumatol 1996; 357: 660-663.
- 3. Scarpa R. Discovertebral erosions and destruction in psoriatic arthritis. J Rheumatol 2000; 27: 975 978.
- Bruzzese V. Spondylodiscitis as the only clinical manifestation of the onset of psoriatic spondyloarthritis. Reumatismo 2011; 63:38 43.
- Queiro R, Tejon P, Alonso S, Alperi M, Ballina J. Erosive discovertebral lesion (Andersson lesion) as the first sign of disease in axial psoriatic arthritis. Scand J Rheumatol 2013; 42: 220 225.
- Queiro R, Belzunegui J, Gonzalez C, De DJ, Sarasqueta C, Torre JC, Figueroa M. Clinically asymptomatic axial disease in psoriatic spondyloarthropathy. A retrospective study. Clin Rheumatol 2002; 21:10 13.