The role of medical therapy in refractory pigmented villonodular synovitis

Rodrigues IM1*, Fernandes BM2*, Chaves MM3, Costa FR1, Costa L2, Bernardes M2, Pimenta M1

ACTA REUMATOL PORT. 2021;46:370-371

Dear Editor,

Pigmented villonodular synovitis (PVNS) is a rare benign condition characterized by synovial proliferation in a joint that affects mostly young adults and is usually monoarticular, with the knee being the most frequently involved joint¹.

The etiology is unclear but a specific translocation involving the colony stimulating factor 1 (CSF-1) and the collagen 6A3 genes has been identified in PVNS cells². The most common symptoms are pain, joint effusion and swelling, with thickening of the synovium being a frequent feature in the histologic examination as well as the presence of lymphocytes, multinucleated giant cells and xanthoma cells. The synovium usually appears brownish due to hemosiderin deposition³.

Magnetic resonance imaging (MRI) is the gold standard imaging technique with characteristic findings: on T1- and T2-weighted images the synovial mass displays low signal intensity and on gradient-echo sequences, a magnetic susceptibility artifact (blooming artifact) is pathognomonic of PVNS⁴. Complete synovectomy remains the standard treatment⁵, however, recurrence rates are common (30%-50%)⁴.

We present the case of a 38-year-old male patient referred from Orthopedics to Rheumatology due to refractory diffuse PVNS of the right knee. The diagnosis was made fifteen years earlier and since then, three arthroscopic synovectomies and one open synovectomy have been performed, always with subsequent and significant disease recurrence.

In 2019, in the first clinical appointment in our Rheumatology outpatient clinic, the patient complained of mechanical pain and fluctuant swelling in the right knee, being regularly submitted to intra-articular injections of glucocorticoids (up to 2 times a year) in the last three years, with minimal improvement. On physical examination crepitus, effusion, limited and tender passive flexion (115°) of the right knee were observed. MRI was later performed for further characterization showing extensive and diffuse proliferative changes of the synovial membrane (Figure 1).

Given the severe involvement of the joint and the disease's refractoriness to multiple surgical interventions, the case was discussed in a multidisciplinary team meeting and it was decided to start off-label treatment with oral imatinib (400mg/day). After six months of treatment, the patient did not present new episodes of right knee swelling requiring arthrocentesis, only complaining of occasional mechanical pain responsive to etoricoxib. Physical examination showed improvement in the maximum passive flexion (125°) of the right knee, with no tenderness.

Indeed, after twelve months of treatment, not only the patient referred continuous improvement of the clinical symptoms, but also the MRI showed no progression of synovial proliferation, with slightly decreased in hemosiderin deposition (Figure 1). No intolerance or adverse events were observed and the patient is still on imatinib.

Recent evidence has shown that a t(1;2) translocation implicating the collagen 6A3 gene and CSF1 gene is present in PVNS cells. This fusion gene is thought to encode a fusion protein that attracts non-neoplastic cells expressing macrophage colony stimulating factor receptor (M-CSFR)⁶. Imatinib, a tyrosine kinase inhibitor, has been claimed to block M-CSFR activation, supporting its use as a new therapeutic agent for PNVS⁷. In fact, several case reports and small studies have demonstrated a positive response with imatinib^{6,8,9}, suggesting it might be a potential therapeutic agent for patients with refractory PVNS.

Recently, pexidartinib also a tyrosine kinase inhibitor that selectively inhibits CSF1R, was approved by the Food and Drug Administration for the treatment of PVNS, based on ENLIVEN study, becoming the first drug approved for PVNS¹⁰. This drug is not yet ap-

^{*}These authors contributed equally to this work

^{1.} Serviço de Radiologia, Centro Hospitalar Universitário São João, Porto, Portugal;

^{2.} Serviço de Reumatologia, Centro Hospitalar Universitário São João, Porto, Portugal;

^{3.} Serviço de Radiologia, Hospital do Divino Espírito Santo, Ponta Delgada, Portugal.

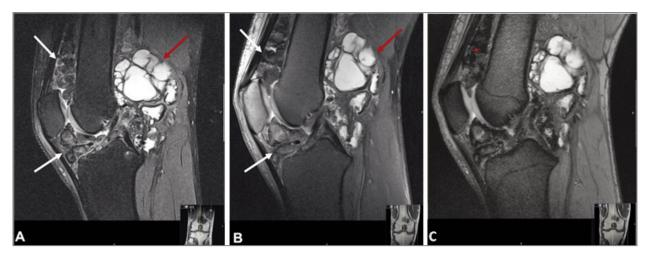

FIGURE 1. Sagittal T2 weighted turbo

spin-echo images (A and B) show multiple frondlike foci of low signal intensity that represent hemosiderin-laden synovial tissue (white arrows). The multilocular popliteal cyst (red arrow) might be a way of articular decompression.

Image 1A was acquired in 2019 before treatment with imatinib and image 1B was acquired in 2021 after one year of treatment was completed. Imaging findings in 2021 (image 1B) show a slightly decreased in hemosiderin deposition with no significant synovial progression.

Sagittal T2* weighted gradient echo image (C) shows the blooming artifact*, pathognomonic of PVNS.

proved by European Medicines Agency.

This case emphasizes the positive results of imatinib use in clinical improvement and imaging stability of PVNS, suggesting it may be an option in patients with disease recurrence or in whom surgery is not viable and would result in significant functional impairment.

CORRESPONDENCE TO

Bruno Miguel Fernandes

Serviço de Reumatologia, Centro Hospitalar Universitário São João Alameda Prof. Hernâni Monteiro, 4200-319 Porto E-mail: bfernandesmg@gmail.com

REFERENCES

- Cupp JS, Miller MA, Montgomery KD, Nielsen TO, O'Connell JX, Huntsman D, et al. Translocation and expression of CSF1 in pigmented villonodular synovitis, tenosynovial giant cell tumor, rheumatoid arthritis and other reactive synovitides. Am J Surg Pathol. 2007 Jun;31(6):970-976.
- Mendenhall WM, Mendenhall CM, Reith JD, Scarborough MT, Gibbs CP, Mendenhall NP. Pigmented villonodular synovitis. Am J Clin Oncol. 2006 Dec;29(6):548-550.
- 3. Llauger J, Palmer J, Rosón N, Bagué S, Camins A, Cremades R.

Radiographics. Nonseptic monoarthritis: imaging features with clinical and histopathologic correlation. Radiographics. 2000 Oct;20 Spec No:S263-78.

- 4. Garner HW, Ortiguera CJ, Nakhleh RE. Pigmented villonodular synovitis. Radiographics. 2008 Sep-Oct;28(5):1519-1523.
- Temple HT. Pigmented villonodular synovitis therapy with MSCF-1 inhibitors. Curr Opin Oncol. 2012 Jul;24(4):404-408.
- Blay JY, El Sayadi H, Thiesse P, Garret J, Ray-Coquard I. Complete response to imatinib in relapsing pigmented villonodular synovitis/tenosynovial giant cell tumor (PVNS/TGCT). Ann Oncol. 2008 Apr;19(4):821-822.
- Dewar AL, Cambareri AC, Zannettino AC, Miller BL, Doherty KV, Hughes TP, et al. Macrophage colony-stimulating factor receptor c-fms is a novel target of imatinib. Blood. 2005 Apr 15;105(8):3127-3132.
- Stacchiotti S, Crippa F, Messina A, Pilotti S, Gronchi A, Blay JY, et al, Response to imatinib in villonodular pigmented synovitis (PVNS) resistant to nilotinib. Clin Sarcoma Res. 2013 May 13;3(1):8.
- Gouin F. Nilotinib in locally advanced pigmented villonodular synovitis: challenges of a new targeted therapy. Lancet Oncol. 2018 May;19(5):584-586.
- 10. Tap W. ENLIVEN study: Pexidartinib for tenosynovial giant cell tumor (TGCT). Future Oncol. 2020 Sep;16(25):1875-1878.